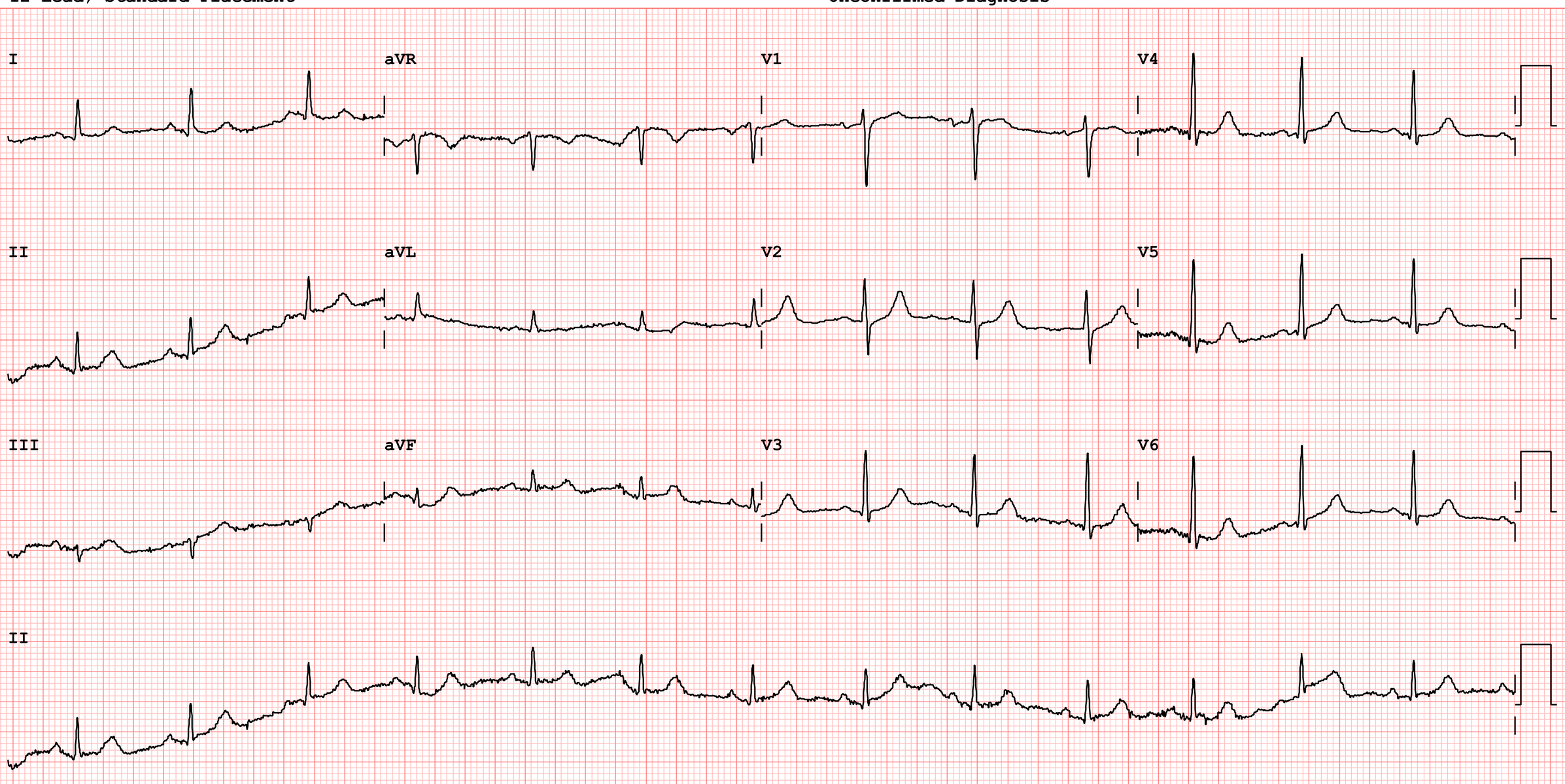
VINJAMURI MANOHARSWAMY 06/08/2021 11:13:30

78 Years Male SRINIVASA HEART CENTRE,HNK,WGL.

Rate	81	. SINUS RHYTHM.....normal P axis, V-rate 50- 99
RR	741	. BORDERLINE LOW VOLTAGE, EXTREMITY LEADS.....all extremity leads <0.6mV
PR	146	. ABNORMAL R-WAVE PROGRESSION, EARLY TRANSITION.....QRS area>0 in V2
QRSD	88	. BASELINE WANDER IN LEAD(S) III,aVL,aVF
QT	373	
QTcB	433	
QTcF	412	
--AXIS--		
P	36	
QRS	8	- OTHERWISE NORMAL ECG -
T	61	

12 Lead; Standard Placement Unconfirmed Diagnosis



Device: Speed: 25 mm/sec Limb: 10 mm/mV Chest: 10.0 mm/mV F 60~ 0.15-150 Hz 100B CL P?